

# Trichomoniasis

Mary K. Klassen-Fischer and  
Izzat S. Ali

## Introduction

### Definition

Trichomoniasis generally refers to infection of the genitourinary tract by the flagellate protozoon *Trichomonas vaginalis*. Trichomoniasis also applies to infection of the intestinal tract by *Trichomonas hominis* (*Pentatrichomonas hominis*) and infection of the oral cavity by *Trichomonas tenax* (*Trichomonas buccalis* and *Trichomonas elongata*). *Trichomonas hominis* and *T. tenax* will be discussed separately at the end of this chapter, since both are usually considered nonpathogenic in humans.

Unusual presentations of *T. tenax* infection have been reported in the lung,<sup>1-3</sup> submaxillary gland,<sup>4</sup> lymph node,<sup>5</sup> and body cavity.<sup>6</sup> Unusual sites of *T. vaginalis* infections have been described in the brochopulmonary tree,<sup>2,7-10</sup> body cavities,<sup>11-12</sup> esophagus,<sup>13</sup> and testes.<sup>14</sup> There appears to be substantial genomic diversity among *T. vaginalis* in the United States.<sup>15</sup>

### General Considerations

Donné first identified *T. vaginalis* in 1836 in a vaginal discharge.<sup>16</sup> He believed the motile organism was the etiologic agent of vaginitis, but other investigators thought it was a commensal. In 1916 Hoehne demonstrated that eradicating *T. vaginalis* alleviated vaginitis.<sup>17</sup> Treatment for trichomoniasis was not widely available until the late 1950s, when Cosar and Jolou discovered that metronidazole was efficacious.<sup>18</sup>

### Epidemiology

In 1995 the World Health Organization estimated that there were 170 million cases of trichomoniasis worldwide, making it the most common nonviral sexually transmitted disease.<sup>19</sup> Incidence is highest among the poor and undereducated, and in individuals who are sexually promiscuous.<sup>1,20</sup> Estimates of the prevalence of *T. vaginalis* vary with geographic location, methods of detection, and study settings (gynecologic clinics, sexually transmitted disease clinics, etc). Frequency rates for unselected female populations in developed countries range from 5% to 15%.<sup>1,21-23</sup>



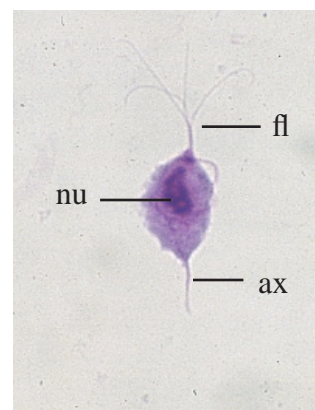

**Figure 7.1**  
Whole mount of *Trichomonas vaginalis* trophozoite from culture. Note 4 anterior flagella (fl), nucleus (nu), and axostyle (ax). Giemsa x1030

Report Documentation Page				Form Approved OMB No. 0704-0188	
Public reporting burden for the collection of information is estimated to average 1 hour per response, including the time for reviewing instructions, searching existing data sources, gathering and maintaining the data needed, and completing and reviewing the collection of information. Send comments regarding this burden estimate or any other aspect of this collection of information, including suggestions for reducing this burden, to Washington Headquarters Services, Directorate for Information Operations and Reports, 1215 Jefferson Davis Highway, Suite 1204, Arlington VA 22202-4302. Respondents should be aware that notwithstanding any other provision of law, no person shall be subject to a penalty for failing to comply with a collection of information if it does not display a currently valid OMB control number.					
1. REPORT DATE <b>JUN 2011</b>		2. REPORT TYPE		3. DATES COVERED <b>00-00-2011 to 00-00-2011</b>	
4. TITLE AND SUBTITLE <b>Trichomoniasis</b>				5a. CONTRACT NUMBER	
				5b. GRANT NUMBER	
				5c. PROGRAM ELEMENT NUMBER	
6. AUTHOR(S)				5d. PROJECT NUMBER	
				5e. TASK NUMBER	
				5f. WORK UNIT NUMBER	
7. PERFORMING ORGANIZATION NAME(S) AND ADDRESS(ES) <b>Inova Central Laboratory,2832 Juniper Street,Fairfax,VA,22031</b>				8. PERFORMING ORGANIZATION REPORT NUMBER	
9. SPONSORING/MONITORING AGENCY NAME(S) AND ADDRESS(ES)				10. SPONSOR/MONITOR'S ACRONYM(S)	
				11. SPONSOR/MONITOR'S REPORT NUMBER(S)	
12. DISTRIBUTION/AVAILABILITY STATEMENT <b>Approved for public release; distribution unlimited</b>					
13. SUPPLEMENTARY NOTES <b>See also ADA545141. Chapter 7 from e-book, Topics on the Pathology of Protozoan and Invasive Arthropod Diseases.</b>					
14. ABSTRACT					
15. SUBJECT TERMS					
16. SECURITY CLASSIFICATION OF:			17. LIMITATION OF ABSTRACT <b>Same as Report (SAR)</b>	18. NUMBER OF PAGES <b>8</b>	19a. NAME OF RESPONSIBLE PERSON
a. REPORT <b>unclassified</b>	b. ABSTRACT <b>unclassified</b>	c. THIS PAGE <b>unclassified</b>			

Frequency rates of up to 70% are reported among low socioeconomic groups and from sexually transmitted disease clinics.<sup>1,24</sup> Epidemiologic studies in the United States indicate that 3 to 5 million women are infected with *T. vaginalis* annually.<sup>25</sup> Some general frequency data follow: 5% (family planning clinics), 13% to 25% (gynecologic clinics), 7% to 35% (sexually transmitted disease clinics), 50% to 75% (female sex workers),<sup>20,26</sup> 4% adolescent females,<sup>27</sup> and 32% incarcerated females.<sup>28</sup>

The prevalence of *T. vaginalis* in males has not been studied as extensively as in females.<sup>29</sup> Estimates vary from 4% to 20% of men with urethritis<sup>30-33</sup> to 20% to 40% of male sexual partners of infected females.<sup>1,33,34</sup> Frequency among males is less than those cited for the respective female populations.<sup>1,28</sup>

## Infectious Agent

### Morphologic Description

Strains of *T. vaginalis* vary serologically, antigenically, and morphologically. However, differences in size, growth rate, and virulence are insufficient to warrant clinical subdivision.<sup>1,22</sup>

*Trichomonas vaginalis* is the largest trichomonad infecting humans.<sup>35</sup> The infecting form is the trophozoite, the motile feeding stage. *Trichomonas vaginalis* typically has 4 anterior free flagella that originate in a kinetosomal complex (basal body) (Fig 7.1). A fifth flagellum extends posteriorly along the margin of the undulating membrane, and propels the organism. The fifth flagellum and undulating membrane usually do not extend beyond two thirds of the length of the cell. A parabasal body, analogous to a Golgi apparatus, is often attached by fibrils to the kinetosome of the flagella. Remaining organelles include a nucleus, axostyle (supporting structure), costa, and pelta (structural significance unknown). Hydrogonesomes are located along the axostyle and costa. The cytoplasm also contains free and membrane-



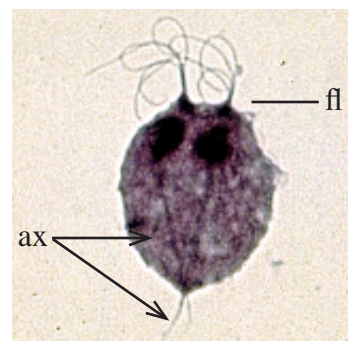

**Figure 7.2**

Whole mount of dividing *Trichomonas vaginalis* trophozoite from culture. Note 2 sets of anterior flagella (fl), 2 nuclei, and 2 axostyles (ax). Giemsa x1320

bound ribosomes, glycogen vacuoles, and large vacuoles.<sup>22</sup> Pseudopodia-like extensions are used for attachment and feeding, but not movement.<sup>36</sup>

By light microscopy, *T. vaginalis* is ovoid to spherical or piriform, and approximately the size of a histiocyte (7µm to 23µm by 5µm to 12µm). Flagella are retained in wet mounts (Figs 7.1 & 7.2) but lost in alcohol-fixed, Papanicolaou-stained material (Figs 7.3 and 7.4). In Papanicolaou-stained material, the organism may be hazy and poorly defined. It is gray-green, has a round or elliptical nucleus located centrally or eccentrically, and may have eosinophilic granules in the cytoplasm derived from ingested erythrocytic material (Figs 7.3 & 7.4).<sup>37</sup> Multinucleated forms are occasionally observed.<sup>36,38</sup>

*Trichomonas vaginalis* lacks mitochondria, derives most of its energy from glycolysis, and replicates by binary fission. Hydrogonesomes generate hydrogen that combines with oxygen to form an anaerobic atmosphere.<sup>22</sup> Food sources include epithelial cells, yeasts, bacteria, and erythrocytes.<sup>39-41</sup>



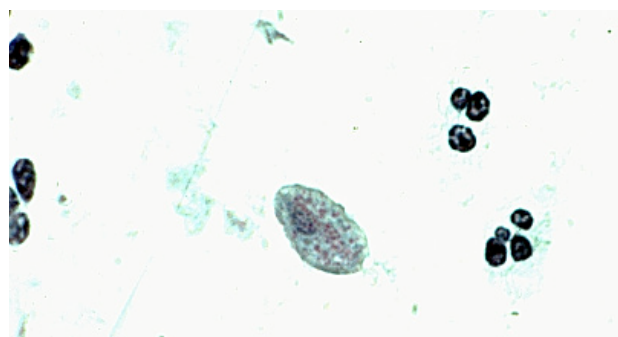

**Figure 7.3**

Single *Trichomonas vaginalis* trophozoite. Note eosinophilic granules and absence of flagella. Pap x1000



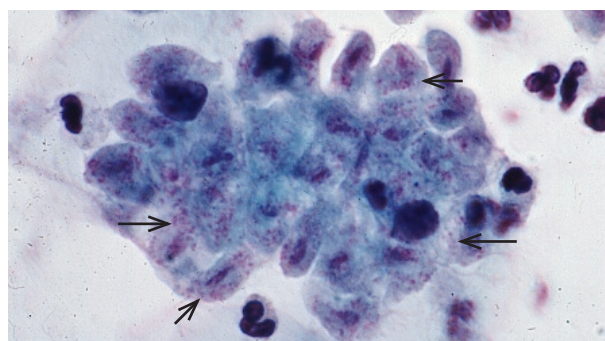

**Figure 7.4**

Aggregate of multiple *Trichomonas vaginalis* organisms. Note eosinophilic granules (arrows) and absence of flagella. Pap x1000

## Transmission

Trichomoniasis is transmitted sexually, although non-sexual transmission is theoretically possible.<sup>42</sup> Newborns are sometimes infected during delivery through the birth canal.<sup>7,10,43</sup> The incubation period is 4 to 28 days in 50% of infected females.<sup>22</sup> Transmission rate is high: 85% of females having sexual contact with infected males and approximately 80% of males having a single sexual exposure to an infected female.<sup>20,33</sup>

## Clinical Features and Pathogenesis

Severity of infection depends upon the virulence of the organism, parasite burden, host environment, and host response. *Trichomonas vaginalis* can survive at any vaginal pH, but develops fully at pH 6 to 7. Severity increases during the late secretory phase of the menstrual cycle, during menstruation, and during pregnancy.<sup>44</sup> The exact mechanism of host tissue destruction is not known, but it appears that *T. vaginalis* damages tissue by direct contact and by cytotoxicity.<sup>45,46</sup> Proteins found on *T. vaginalis* but not on *T. tenax* may be key to the pathogenicity and virulence of *T. vaginalis*.<sup>47</sup> Neutrophils are the predominant host response and inhibit deep invasion into host tissue.<sup>48,49</sup> The efficacy of host response in female patients is unknown, but repeated infections do not confer protective immunity.<sup>20</sup>

In females, the organism resides most frequently in the vagina, Skene's glands, and urethra. Cervical mucus acts as a barrier to *T. vaginalis* and inhibits infection beyond the cervix.<sup>1,36,50,51</sup> No evidence links *T. vaginalis* to pelvic inflammatory disease, spontaneous abortion, or sterility, nor is there convincing evidence that *T. vaginalis* causes squamous intraepithelial lesions or cervical carcinoma.<sup>52-57</sup>

*Trichomonas vaginalis* infection in females ranges from asymptomatic (10% to 50%) to severely symptomatic.<sup>58,59</sup> Approximately one third of asymptomatic females become symptomatic within 6 months. Green, foamy vaginal discharge is the most common presentation in symptomatic women.<sup>20,60</sup> Other symptoms include pruritus, red and edematous vulva and vagina, "strawberry" cervix, vaginal bleeding, dyspareunia, and enlarged and tender lymph nodes. Lymphadenopathy is rare.<sup>22</sup> A yellow-green, malodorous vaginal discharge is usually associated with accompanying bacterial infection. In addition to vaginitis and Bartholinitis, the lower urinary tract may be infected, resulting in dysuria, urinary frequency, cystitis, urethritis, and infection of Skene's glands.<sup>61</sup> Vaginal trichomoniasis may be associated with bacterial vaginosis, candidiasis, gonorrhea, and syphilis.<sup>46,62,63</sup> Concurrent infections with herpes simplex virus and human papillomavirus are also noted. Respiratory or pharyngeal infections may occasionally be seen.<sup>2,7-10</sup>

In males, the organism resides in the urethra and prostate. Most males infected with *T. vaginalis* are asymptomatic.<sup>46</sup> Reported symptoms include urethral discharge and,

less commonly, dysuria, pruritus, prostatitis, orchitis, and epididymitis.<sup>14,31</sup> In a study of trichomoniasis in males, 59% of patients experienced spontaneous regression within 2 weeks; 41% had infections that persisted for 2 weeks or longer. In patients with spontaneous regression of *T. vaginalis*, symptoms were minimal or not apparent, the organism was not evident in large numbers, and the interval between last exposure and detection was relatively long. The reverse was true for male patients with persistent infection.<sup>33</sup>

## Pathologic Features

The appearance of *T. vaginalis* in conventional Papanicolaou (Pap) smears varies widely. In nearly a quarter of cases of trichomoniasis, the organism appears without accompanying background and cellular changes.<sup>55</sup> Background milieu and cytologic features may be minimal or marked. The smear background can be clean or "dirty," with relatively uniform proteinaceous debris (Fig 7.5). Inflammatory response may be mild or intense, with numerous neutrophils and few lymphocytes, plasma cells, and histiocytes. Leukocytes may appear singly or in aggregates (sometimes called cannonballs) around epithelial cells (Fig 7.6). Inflammation may cause a spread maturation index, resulting in an increased number of parabasal cells or superficial cells. The increased number of superficial cells, apparently caused by increased epithelial vascularity,<sup>55</sup> can produce a greater number of eosinophils than would normally be expected on a well-stained Pap smear.

Squamous epithelial cells often exhibit inflammatory changes such as slight cellular hypertrophy, slight nuclear enlargement, hyperchromasia, and binucleation (Fig 7.7). Perinuclear halos are often prominent (Fig 7.8). Pyknosis and karyorrhexis, degenerative changes associated with inflammation, may also be noted. These changes affect squamous epithelial cells more often than endocervical cells. Endocervical cells, however, can exhibit slight nuclear and nucleolar enlargement and hyperchromasia (Fig 7.9). Bac-



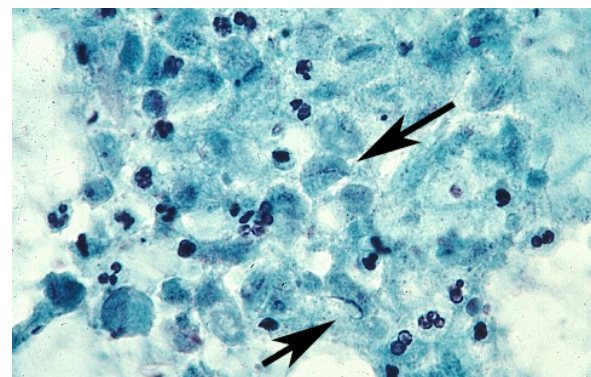

**Figure 7.5**

Numerous trichomonads (arrows) amid proteinaceous debris ("dirty" smear background) sometimes seen in vaginal trichomoniasis. Debris is usually more uniform than in tumor diathesis. Pap x630





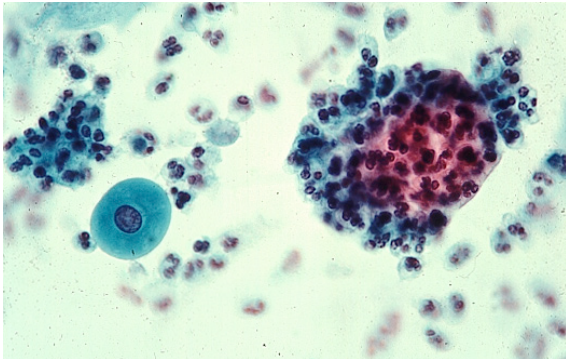

**Figure 7.6**  
Acute inflammatory cells aggregating around epithelial cell at right (cannonball appearance). Structures represent nonspecific inflammatory response, but are often associated with trichomoniasis. Pap x630



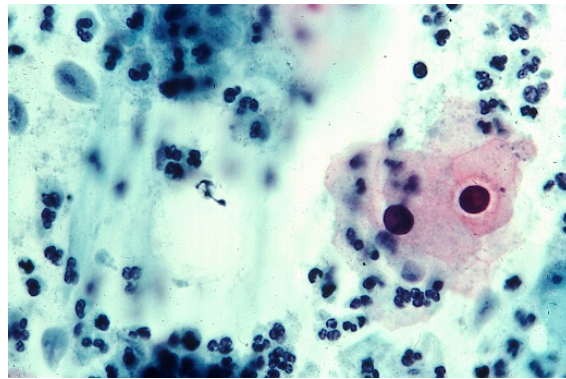

**Figure 7.8**  
Slightly enlarged, hyperchromatic nuclei and perinuclear halo associated with vaginal trichomoniasis. Pap x630

teria (including *Leptothrix*), fungi, herpes simplex virus, and human papillomavirus may be evident along with *T. vaginalis* (Fig 7.10). In the vast majority of cases, the cellular changes associated with *T. vaginalis* infection are readily distinguishable from squamous intraepithelial lesions or carcinoma. However, 2 factors should be noted. First, increased cellular maturation in postmenopausal women may simulate increased estrogen levels, requiring a meticulous search for the organism. Second, reparative processes due to epithelial destruction are sometimes cytologically evident on Pap smears. Typical repair is easily identified; atypical repair is more difficult to differentiate from epidermoid or endocervical carcinoma (Figs 7.11 & 7.12). A “dirty” slide background, increased cellular maturation or eosinophilia, aggregates of inflammatory cells, and perinuclear halos all suggest a trichomonal infection.

Histologically, *T. vaginalis* elicits a somewhat generalized inflammatory response in approximately two thirds of infected patients.<sup>55,64</sup> As described by Koss, blood vessels within papillae are often distended, especially in postmenopausal women.<sup>55</sup> Elongation of the papillae is variable,



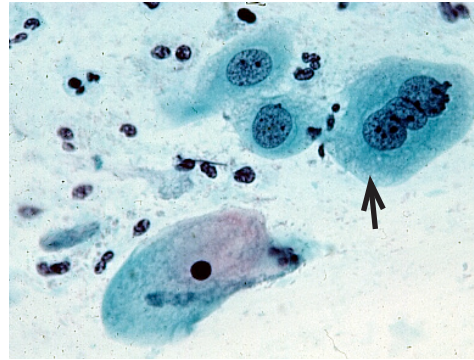

**Figure 7.7**  
Cellular hypertrophy, slight nuclear enlargement, hyperchromatism, and bi- or multinucleation in epithelial cells (arrow). Nuclear enlargement is generally within limits of inflammatory cell changes (less than 3 times the size of intermediate cell nucleus). Pap x630



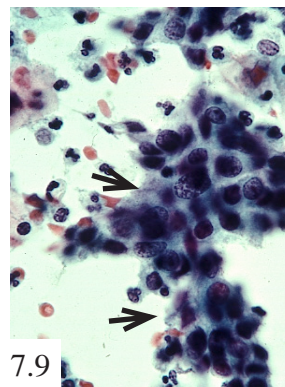

7.9



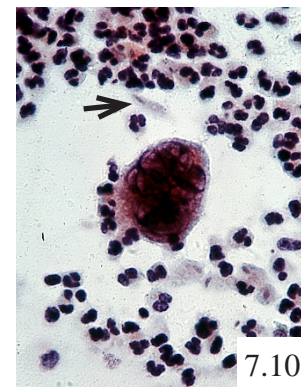

7.10



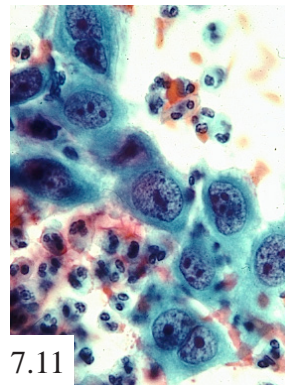

7.11



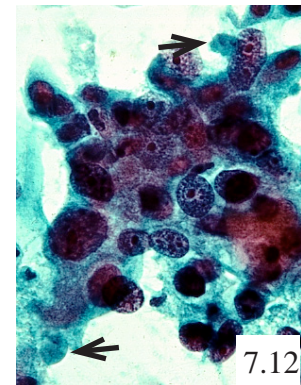

7.12

**Figure 7.9**  
Slight nuclear enlargement and hyperchromatism of endocervical cells due to *Trichomonas vaginalis* infection (arrows). Nucleoli may be more prominent than usual. Pap x630

**Figure 7.10**  
Concurrent herpes simplex virus inclusion (center) and trichomonads (arrow). Pap x630

**Figure 7.11**  
Atypical repair is differentiated from squamous cell carcinoma (see Figure 7.12) by single layer of cells exhibiting well-defined borders. Pap x630

**Figure 7.12**  
Squamous cell carcinoma showing characteristic syncytial grouping of cells with loss of polarity (also present in layer of atypical reparative cells) and pronounced nuclear crowding. Note trichomonads (arrows). Pap x630



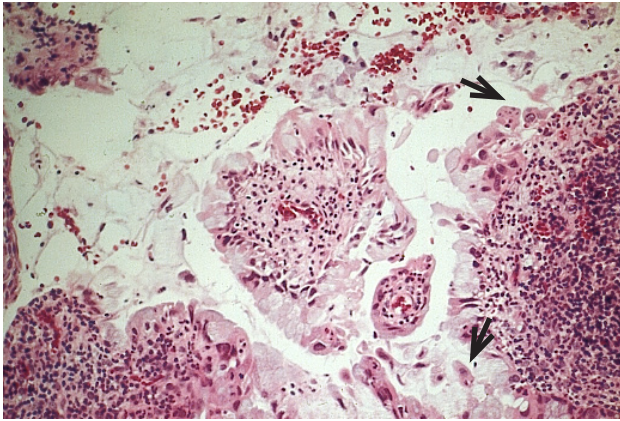

**Figure 7.13**  
Histologic section from patient with trichomoniasis (arrows) and nonspecific cervicitis. x300

sometimes producing stasis, margination and migration of neutrophils, and papillitis. The strawberry appearance of the cervix is caused by vascular distention and hemorrhage. Edema of the squamous epithelium is accompanied by separation of the epithelial cells. Perinuclear halos, correlative in cytologic material, are characteristically observed in all layers of the epithelium. In nontrichomonal cervicitis, perinuclear halos are less frequently observed and are present only in the basal layer. Layers of squamous epithelium exfoliate, exhibit cytologic features previously described, and become more vulnerable to infection. Necrosis and ulceration can occur, and purulent material may coat the eroded surface. Mild or marked basal-cell hyperactivity is occasionally seen and is exclusive to trichomonal cervicitis. Squamous metaplasia is frequently observed. Because the organism is noninvasive, underlying connective tissue stroma is usually unaffected (Fig 7.13).<sup>65</sup> Trichomonads are rarely observed in tissue sections; Figures 7.14 and 7.15 show trichomonads in the intestinal lumen of an infected monkey.

## Diagnosis

Identification of trichomoniasis depends on finding an intact *T. vaginalis* in preparations of wet mount smears of vaginal (Figs 7.16 & 7.17), cervical, or urethral secretions. Numerous studies have compared the sensitivity and specificity of various diagnostic techniques.<sup>66-73</sup> Culture, antibody-related, and molecular biologic methods can provide up to 95% sensitivity in vaginal specimens.<sup>67</sup> Though not the most sensitive, wet mounts and Pap smears are used in clinical settings because they are cost-effective and easy to collect and evaluate.<sup>74</sup> Wet mounts are most often used to detect *T. vaginalis* in symptomatic patients; Pap smears are useful for asymptomatic patients.<sup>1,66,75</sup> It is important to avoid fecal contamination of specimens because of the



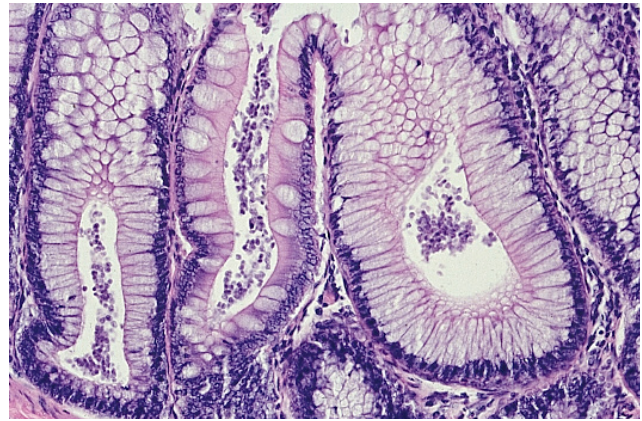

**Figure 7.14**  
Trichomonads fill intestinal crypts of monkey. x160

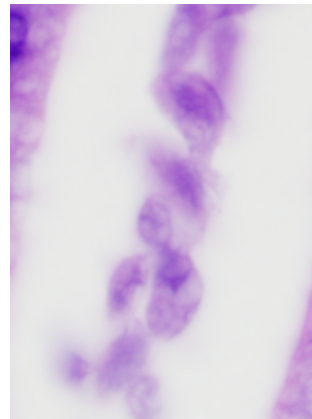

**Figure 7.15**  
Trichomonads averaging 8 by 5  $\mu\text{m}$  in intestine of monkey. x800



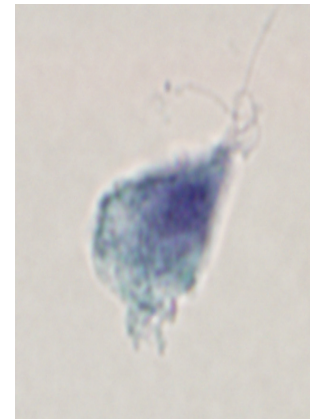

**Figure 7.16**  
Thin Prep® smear of *Trichomonas vaginalis* using liquid-based cytology. Note flagella, nucleus, and clean background compared to Figure 7.3. Pap original magnification x1000.

possibility of *T. hominis* in stool. FDA-cleared tests for trichomoniasis in women include OSOM® Trichomonas Rapid Test (Genzyme Diagnostics, Cambridge, Massachusetts), an immunochromatographic capillary flow dipstick technology, and the Affirm™ VP III (Becton Dickinson, San Jose, California), a nucleic acid probe test that detects *T. vaginalis*, *Gardnerella vaginalis*, and *Candida albicans*. Each of these tests, which are performed on vaginal secretions, have a sensitivity of >83% and a specificity of >97%. Both tests are considered point-of-care diagnostics. The results of the OSOM Trichomonas Rapid Test are available in approximately 10 minutes, whereas results of the Affirm VP III are available within 45 minutes. Although these tests tend to be more sensitive than those requiring vaginal wet preparation, false positives might occur, espe-



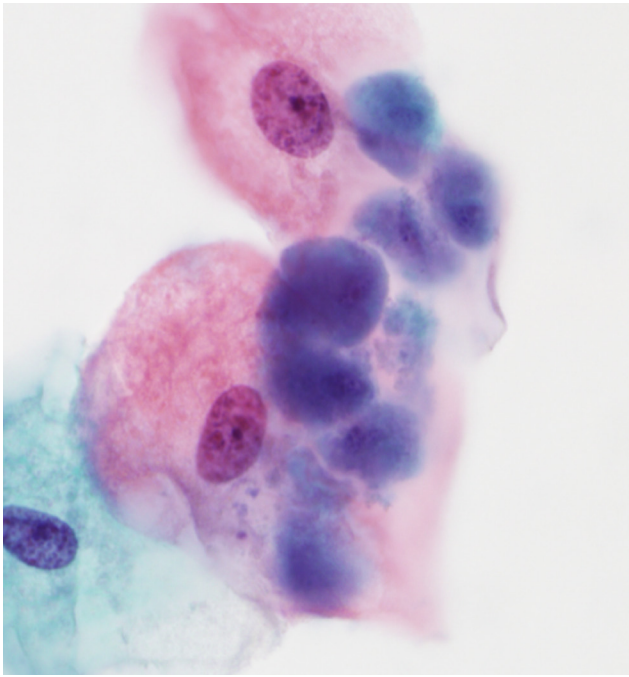

**Figure 7.17**  
Thin Prep® smear of *Trichomonas vaginalis*. Note aggregate of multiple organisms attached to vaginal cells. Compare to Figure 7.4. Pap original magnification x1000.

cially in populations with a low prevalence of disease.<sup>60</sup>

## Treatment

The standard treatment for *T. vaginalis* infection is oral administration of metronidazole (Flagyl®), tinidazole, or ornidazole. Of these drugs, only metronidazole and tinidazole are approved for use in the United States. Metronidazole is administered either by a single 2g oral dose or by a 500 mg oral dose 2 times/day for 7 days. Cure rates for both regimens are essentially the same and are optimized when both sexual partners are treated simultaneously.<sup>60,76</sup> Tinidazole is given 2g orally in a single dose.<sup>60</sup> If treatment failure occurs with metronidazole 2g single dose, and reinfection is excluded, the patient can be treated with metronidazole 500 mg orally twice daily for 7 days. For patients failing this regimen, treatment with tinidazole or metronidazole at 2g orally for 5 days should be considered.<sup>60</sup> In a small percentage of treated patients, metronidazole produces side effects such as nausea, vomiting, diarrhea, darkening of the urine, generalized skin reactions, and an unpleasant or metallic taste.<sup>1,77</sup> Short-term side effects usually peak 72 to 96 hours after administration of the drug.<sup>78</sup> Adverse neurologic reactions have been reported with long-term therapy.

Vaginal trichomoniasis has been associated with adverse pregnancy outcomes, particularly premature rupture of membranes, preterm delivery, and low birth weight. How-



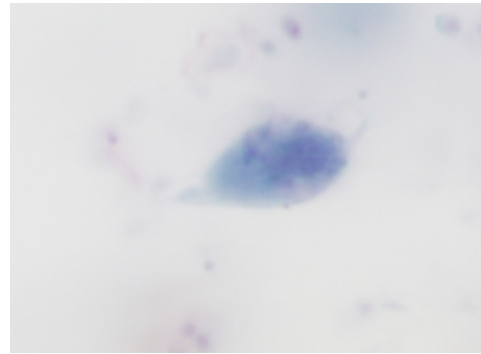

**Figure 7.18**  
Fecal smear of intestinal *Trichomonas hominis*. Pap original magnification x1000.

ever, metronidazole treatment has not been shown to reduce perinatal morbidity. Although some trials suggest the possibility of increased prematurity or low birth weight after metronidazole treatment, limitations of the studies prevent definitive conclusions regarding risks for treatment.<sup>60</sup> Metronidazole crosses the placenta during pregnancy. Taking metronidazole during the second and third trimesters of pregnancy is controversial because of the drug's carcinogenicity in laboratory animals.<sup>79</sup> Opinions vary as to the drug's safety for nursing mothers. Infected neonates should be treated only if they are symptomatic; dosages of 10 to 30 mg/kg body weight daily for 5 to 8 days have proven curative. Older children with *T. vaginalis* infection should be treated with 15 mg/kg body weight in 3 oral doses daily for 7 to 10 days.<sup>78</sup> There is no conclusive evidence that standard metronidazole regimens are carcinogenic in humans.<sup>78,80,81</sup>

## *Trichomonas hominis* and *Trichomonas tenax*

Trophozoites of the intestinal commensal *T. hominis* are ovoid and 6 to 14  $\mu\text{m}$  by 4 to 7  $\mu\text{m}$  (Fig 7.18). *Trichomonas hominis* has 5 anterior free flagella and is distinguished from *T. vaginalis* by a sixth flagellum that extends beyond the undulating membrane and the cell. It is prevalent in tropical climates, is present in children more than adults, and is transmitted via contaminated food.<sup>1</sup> *Trichomonas tenax*, a commensal of the oral cavity, has 4 anterior flagella, is smaller than *T. hominis*, and is distributed worldwide. It is most commonly found in older adults and is transmitted by kissing.



## References

- Honigberg BM. Trichomonads of importance in human medicine. In: Kreier JP, ed. *Parasitic Protozoa*. Vol 2. New York, NY: Academic Press; 1978:276-454.
- Hersh SM. Pulmonary trichomoniasis and *Trichomonas tenax*. *J Med Microbiol*. 1985;20:1-10.
- Shiota T, Arizono N, Morimoto T, Shimatsu A, Nakao K. *Trichomonas tenax* empyema in an immunocompromised patient with advanced cancer. *Parasite*. 1998;5:375-377.
- Dubouché C, Mogenet M, Perie G. Salivary trichomoniasis. A case report of infestation of a submaxillary gland by *Trichomonas tenax*. *Arch Pathol Lab Med*. 1995;119:277-279.
- Dubouché C, Farto-Bensasson F, Cheron M, Peltier JY, Beauvils F, Perie G. Lymph node infection by *Trichomonas tenax*: report of a case with co-infection by *Mycobacterium tuberculosis*. *Hum Pathol*. 2000;31:1317-1321.
- Memik F. Trichomonads in pleural effusion. *JAMA*. 1968;204:1145-1146.
- Temesvári P, Kerekes A, Tege A, Szarka K. Demonstration of *Trichomonas vaginalis* in tracheal aspirates in infants with early respiratory failure. *J Matern Fetal Neonatal Med*. 2002;11:347-349.
- Wang HK, Jerng JS, Su KE, Chang SC, Yang PC. *Trichomonas empyema* with respiratory failure. *Am J Trop Med Hyg*. 2006;75:1234-1236.
- Dubouché C, Noel C, Durand-Joly I, et al. Pulmonary coinfection by *Trichomonas vaginalis* and *Pneumocystis* sp. as a novel manifestation of AIDS. *Hum Pathol*. 2003;34:508-511.
- Carter JE, Whithaus KC. Neonatal respiratory tract involvement by *Trichomonas vaginalis*: a case report and review of the literature. *Am J Trop Med Hyg*. 2008;78:17-19.
- Hammond TL, Hankins GD, Snyder RR. Transvaginal-peritoneal migration of *Trichomonas vaginalis* as a cause of ascites. A report of two cases. *J Reprod Med*. 1990;35:179-181.
- Straube E, Ockert G, Koch H, Schneider A, Diener C, Hartmann M. Peritonitis caused by *Trichomonas*--a preliminary case report. *Zentralbl Bakteriol*. 1991;275:394-396.
- Borczuk AC, Hagan R, Chipty F, Brandt LJ. Cytologic detection of *Trichomonas esophagitis* in a patient with acquired immunodeficiency syndrome. *Diagn Cytopathol*. 1998;19:313-316.
- Lloyd GL, Case JR, De Frias D, Brannigan RE. *Trichomonas vaginalis* orchitis with associated severe oligoasthenoteratospermia and hypogonadism. *J Urol*. 2003;170:924.
- Meade JC, de Mestral J, Stiles JK, et al. Genetic diversity of *Trichomonas vaginalis* clinical isolates determined by EcoRI restriction fragment length polymorphism of heat-shock protein 70 genes. *Am J Trop Med Hyg*. 2009;80:245-251.
- Kampmeier RH. Description of *Trichomonas vaginalis* by MA Donné. *Sex Transm Dis*. 1978;5:119.
- Hoehne O. Management of *Trichomonas colpitidis* [in German]. *Zentralbl Gynakol*. 1916;40:113-118.
- Cosar C, Julou L. The activity of 1-(2-hydroxyethyl)-2-methyl-5-nitroimidazole (R.P. 8823) against experimental *Trichomonas vaginalis* infections [in French]. *Ann Inst Pasteur (Paris)*. 1959;96:238-241.
- Gerbase AC, Rowley JT, Heymann DH, Berkley SF, Piot P. Global prevalence and incidence estimates of selected curable STDs. *Sex Transm Infect*. 1998;74:S12-16.
- Sobel JD. Vaginal infections in adult women. *Med Clin North Am*. 1990;74:1573-1602.
- Sardana S, Sodhani P, Agarwal SS, et al. Epidemiologic analysis of *Trichomonas vaginalis* infection in inflammatory smears. *Acta Cytol*. 1994;38:693-697.
- Thomason JL, Gelbart SM. *Trichomonas vaginalis*. *Obstet Gynecol*. 1989;74:536-541.
- Wathne B, Holst E, Hovelius B, Mardh PA. Vaginal discharge--comparison of clinical, laboratory and microbiological findings. *Acta Obstet Gynecol Scand*. 1994;73:802-808.
- Prins M, Hooykaas C, Coutinho RA, van Doornum GJ, van den Hoek AJ. Incidence and risk factors for acquisition of sexually transmitted diseases in heterosexuals with multiple partners. *Sex Transm Dis*. 1994;21:258-267.
- Sutton M, Sternberg M, Koumans EH, McQuillan G, Berman S, Markowitz L. The prevalence of *Trichomonas vaginalis* infection among reproductive-age women in the United States, 2001-2004. *Clin Infect Dis*. 2007;45:1319-1326.
- Sorvillo F, Kovacs A, Kerndt P, Stek A, Munderspach L, Sanchez-Keeland L. Risk factors for trichomoniasis among women with human immunodeficiency virus (HIV) infection at a public clinic in Los Angeles County, California: implications for HIV prevention. *Am J Trop Med Hyg*. 1998;58:495-500.
- Krashin JW, Koumans EH, Bradshaw-Sydnor AC, et al. *Trichomonas vaginalis* prevalence, incidence, risk factors and antibiotic-resistance in an adolescent population. *Sex Transm Dis*. 2010;37:440-444.
- Freeman AH, Katz KA, Pandori MW, et al. Prevalence and correlates of *Trichomonas vaginalis* among incarcerated persons assessed using a highly sensitive molecular assay. *Sex Transm Dis*. 2010;37:165-168.
- Krieger JN. Trichomoniasis in men: old issues and new data. *Sex Transm Dis*. 1995;22:83-96.
- Giacomini G, Bianchi G, Moretti D. Detection of sexually transmitted diseases by urethral cytology, the ignored male counterpart of cervical cytology. *Acta Cytol*. 1989;33:11-15.
- Krieger JN, Jenny C, Verdon M, et al. Clinical manifestations of trichomoniasis in men. *Ann Intern Med*. 1993;118:844-849.
- Ozibilgin A, Ozbel Y, Alkan MZ, et al. Trichomoniasis in non-gonococcal urethritis among male patients. *J Egypt Soc Parasitol*. 1994;24:621-625.
- Weston TE, Nicol CS. Natural history of trichomonal infection in males. *Br J Ven Dis*. 1963;39:251-257.
- Latif AS, Mason PR, Marowa E. Urethral trichomoniasis in men. *Sex Transm Dis*. 1987;14:9-11.
- Noble ER, Noble GA, Schad GA, MacInnes AJ. *Parasitology. The Biology of Animal Parasites*. 6th ed. Philadelphia, Pa: Lea and Febiger; 1989.
- Jirovec O, Petra M. *Trichomonas vaginalis* and trichomoniasis. In: Dawes B, ed. *Advances in Parasitology*. Vol 6. New York, NY: Academic Press; 1978:117-178.
- Naib ZM. *Exfoliative Cytopathology*. 2nd ed. Boston, Mass: Little Brown; 1976.
- Buckner SB, Mikel U. Unusual and giant forms of *Trichomonas vaginalis* [letter]. *Acta Cytol*. 1983;27:549-550.
- Dailey DC, Chang TH, Alderete JF. Characterization of *Trichomonas vaginalis* haemolysis. *Parasitology*. 1990;101:171-175.
- Lehker MW, Chang TH, Dailey DC, Alderete JF. Specific erythrocyte binding is an additional nutrient acquisition system for *Trichomonas vaginalis*. *J Exp Med*. 1990;171:2165-2170.
- Midlej V, Benchimol M. *Trichomonas vaginalis* kills and eats--evidence for phagocytic activity as a cytopathic effect. *Parasitology*. 2010;137:65-76.
- Pereira-Neves A, Benchimol M. *Trichomonas vaginalis*: in vitro survival in swimming pool water samples. *Exp Parasitol*. 2008;118:438-441.
- Trintis J, Epie N, Boss R, Riedel S. Neonatal *Trichomonas vaginalis* infection: a case report and review of literature. *Int J STD AIDS*. 2010;21:606-607.
- Frost JK. Gynecologic and obstetric cytopathology. In: Novak ER, Woodruff JD, eds. *Gynecologic and Obstetric Pathology*. 6th ed. Philadelphia, Pa: WB Saunders; 1967:575-671.
- Chen WL, Chen JF, Zhong XR, Liang P, Lin W. Ultrastructural and immunohistochemical studies on *Trichomonas vaginalis* adhering to and phagocytizing genitourinary epithelial cells. *Chin Med J (Engl)*. 2004;117:376-381.
- Schwebke JR, Burgess D. Trichomoniasis. *Clin Microbiol Rev*. 2004;17:794-803.
- Alderete JF, Garza GE. Identification and properties of *Trichomonas vaginalis* proteins involved in cytoadherence. *Infect Immun*. 1988;56:28-33.
- Styrt B, Sugarman B, Mummaw N, White JC. Chemorepulsion of trichomonads by products of neutrophil oxidative metabolism. *J Infect Dis*. 1991;163:176-179.
- Ryu JS, Kang JH, Jung SY, et al. Production of interleukin-8 by human neutrophils stimulated with *Trichomonas vaginalis*. *Infect Immun*. 2004;72:1326-1332.
- Herzberg AJ, Silverman JF. Detection of *Trichomonas vaginalis* in endocervical and ectocervical smears. *Diagn Cytopathol*. 1996;14:273-276.
- Akarsu GA. Cytotoxic potential of cervical mucus on *Trichomonas vaginalis* to prevent upper genital tract infections. *Saudi Med J*. 2006;27:735-736.
- Chakrabarti RN, Dutta K, Sarkhel T, Maity S. Cytologic evidence of the association of different infective lesions with dysplastic changes in the uterine cervix. *Eur J Gynaecol Oncol*. 1992;13:398-402.
- Gram IT, Macaluso M, Churchill J, Stalsberg H. *Trichomonas vaginalis* (TV) and human papillomavirus (HPV) infection and the incidence of cervical intraepithelial neoplasia (CIN) grade III. *Cancer Causes Control*. 1992;3:231-236.



54. Hulka BS, Hulka JF. Dyskaryosis in cervical cytology and its relationship to trichomoniasis therapy. A double blind study. *Am J Obstet Gynecol*. 1967;98:180-187.
55. Koss LG, Wolinska WH. *Trichomonas vaginalis* cervicitis and its relationship to cervical cancer. A histocytological study. *Cancer*. 1959;12:1171-1193.
56. Omer EE, Naeem HA, Ali MH, Catterall RD, Erwa HH. Vaginal and cervical abnormalities associated with trichomonal infection. *East Afr Med J*. 1991;68:455-460.
57. Zhang ZF, Begg CB. Is *Trichomonas vaginalis* a cause of cervical neoplasia? Results from a combined analysis of 24 studies. *Int J Epidemiol*. 1994;23:682-690.
58. Peterman TA, Tian LH, Metcalf CA, Malotte CK, Paul SM, Douglas JM, Jr. Persistent, undetected *Trichomonas vaginalis* infections? *Clin Infect Dis*. 2009;48:259-260.
59. Gatski M, Kissinger P. Observation of probable persistent, undetected *Trichomonas vaginalis* infection among HIV-positive women. *Clin Infect Dis*. 2010;51:114-115.
60. Workowski KA, Berman S. Centers for Disease Control and Prevention (CDC). Sexually transmitted diseases treatment guidelines, 2010. *MMWR Recomm Rep*. 2010;59(RR-12):1-110.
61. Fouts AC, Kraus SJ. *Trichomonas vaginalis*: reevaluation of its clinical presentation and laboratory diagnosis. *J Infect Dis*. 1980;141:137-143.
62. Wisdom AR, Dunlop EM. Trichomoniasis: a study of the disease and its treatment. *Br J Ven Dis*. 1965;41:90-96.
63. Allsworth JE, Ratner JA, Peipert JF. Trichomoniasis and other sexually transmitted infections: results from the 2001-2004 National Health and Nutrition Examination Surveys. *Sex Transm Dis*. 2009;36:738-744.
64. Kaur S, Khurana S, Bagga R, Wanchu A, Malla N. Antitrichomonas IgG, IgM, IgA, and IgG subclass responses in human intravaginal trichomoniasis. *Parasitol Res*. 2008;103:305-312.
65. Kiviat NB, Paavonen JA, Wolner-Hanssen P, et al. Histopathology of endocervical infection caused by *Chlamydia trachomatis*, herpes simplex virus, *Trichomonas vaginalis*, and *Neisseria gonorrhoeae*. *Hum Pathol*. 1990;21:831-837.
66. Lara-Torre E, Pinkerton JS. Accuracy of detection of *Trichomonas vaginalis* organisms on a liquid-based papanicolaou smear. *Am J Obstet Gynecol*. 2003;188:354-356.
67. Radonjic IV, Dzamic AM, Mitrovic SM, Arsic Arsenijevic VS, Popadic DM, Kranjic Zec IF. Diagnosis of *Trichomonas vaginalis* infection: The sensitivities and specificities of microscopy, culture and PCR assay. *Eur J Obstet Gynecol Reprod Biol*. 2006;126:116-120.
68. Campbell L, Woods V, Lloyd T, Elsayed S, Church DL. Evaluation of the OSOM *Trichomonas* rapid test versus wet preparation examination for detection of *Trichomonas vaginalis* vaginitis in specimens from women with a low prevalence of infection. *J Clin Microbiol*. 2008;46:3467-3469.
69. El-Moamly AM, Rashad SM. *Trichomonas vaginalis* antigens in vaginal and urine specimens by immunochromatography, compared to culture and microscopy. *J Egypt Soc Parasitol*. 2008;38:573-584.
70. Bravo AB, Miranda LS, Lima OF, Cambas AV, Hernandez ML, Alvarez JM. Validation of an immunologic diagnostic kit for infectious vaginitis by *Trichomonas vaginalis*, *Candida* sp, and *Gardnerella vaginalis*. *Diagn Microbiol Infect Dis*. 2009;63:257-260.
71. Nye MB, Schwebke JR, Body BA. Comparison of APTIMA *Trichomonas vaginalis* transcription-mediated amplification to wet mount microscopy, culture, and polymerase chain reaction for diagnosis of trichomoniasis in men and women. *Am J Obstet Gynecol*. 2009;200:188 e1-7.
72. Diaz N, Dessi D, Dessole S, Fiori PL, Rappelli P. Rapid detection of coinfections by *Trichomonas vaginalis*, *Mycoplasma hominis*, and *Ureaplasma urealyticum* by a new multiplex polymerase chain reaction. *Diagn Microbiol Infect Dis*. 2010;67:30-36.
73. Noel JC, Engohan-Aloghe C. Morphologic criteria associated with *Trichomonas vaginalis* in liquid-based cytology. *Acta Cytol*. 2010;54:582-586.
74. Krieger JN, Tam MR, Stevens CE, et al. Diagnosis of trichomoniasis. Comparison of conventional wet-mount examination with cytologic studies, cultures, and monoclonal antibody staining of direct specimens. *JAMA*. 1988;259:1223-1227.
75. Lossick JG. The diagnosis of vaginal trichomoniasis [editorial]. *JAMA*. 1988;259:1230.
76. Gatski M, Mena L, Levison J, et al. Patient-delivered partner treatment and *Trichomonas vaginalis* repeat infection among human immunodeficiency virus-infected women. *Sex Transm Dis*. 2010;37:502-505.
77. Hager WD, Rapp RP. Metronidazole. *Obstet Gynecol Clin North Am*. 1992;19:497-510.
78. Lossick JG. Treatment of sexually transmitted vaginosis/vaginitis. *Rev Infect Dis*. 1990;Suppl 6:S665-S681.
79. Wendel KA, Workowski KA. Trichomoniasis: challenges to appropriate management. *Clin Infect Dis*. 2007;44 Suppl 3:S123-129.
80. Beard CM, Noller KL, O'Fallon WM, Kurland LT, Dahlin DC. Cancer after exposure to metronidazole. *Mayo Clin Proc*. 1988;63:147-153.
81. Friedman GD, Selby JV. Metronidazole and cancer [letter]. *JAMA*. 1989;261:866.

## Acknowledgements

The authors thank Sally-Beth A.H. Buckner for her major contributions to this chapter